

Katz Chiropractic & Rehab Clinic

2727 Pine Street Unit 1, Boulder, Colorado 80302 303-938-9070

X-Ray Summary Travel Sheet

Trent Ashburn
4/29/1978

1. 11/16/2021	2. 11/16/2021	3. 11/16/2021	1. C1-Horizontal: -26.9° (-29.0°) ARA C2-C7: -25.0°; 40.5% reduction vs normal (-42.0°) Translation C2-C7: 5.1mm forward (0.0mm) C0-C1 Chamberlain's to APL: -26.8° Posterior C2 relative to APL 74.5° 2. ARA C2-C7: 21.3° Translation C2-C7: 77.2mm forward Segmental flexion instability is noted at segments: none Segmental translational instability is noted at segments: none Posterior C2 relative to APL 62.6° 3. ARA C2-C7: -52.9° Translation C2-C7: -49.5mm backward Segmental extension instability is noted at segments: C4-C5, C5-C6, C6-C7 Segmental translational instability is noted at segments: none Posterior C2 relative to APL 63.5° 4. C0-C1 Lat. Flex. Angle: 1.9° C1-C2 Lat. Flex. Angle: 6° Left C1-C2 "overhang" margin: .7 mm left Right C1-C2 "overhang" margin: 1.0 mm left 5. C0-C1 Lat. Flex. Angle: 1.9° C1-C2 Lat. Flex. Angle: 3.2° C1-C2 Overhang: 5.2 mm left C2 Axial Spinous Rotation: 28.8° right
Lateral Cervical	Lateral Cervical Flexion	Lateral Cervical Extension	
4. 11/16/2021	5. 11/16/2021	6. 11/16/2021	6. C0-C1 Lat. Flex. Angle: 1.8° C1-C2 Lat. Flex. Angle: 4° C1-C2 Overhang: -1.5 mm right C2 Axial Spinous Rotation: 19.0° left 7. Cervical Right Oblique notes: 8. Cervical Left Oblique notes: 9. oblique flex facet gap notes:
Left APOM neut.	Right APOM left	Right APOM right	
7. 11/16/2021	8. 11/16/2021	9. 11/16/2021	
Cervical Right Oblique	Cervical Left Oblique	oblique flex facet gap	

Katz Chiropractic & Rehab Clinic

2727 Pine Street Unit 1, Boulder, Colorado 80302 303-938-9070

X-Ray Summary Travel Sheet

Trent Ashburn
4/29/1978

10. 11/16/2021

11. 11/16/2021

12. 11/16/2021



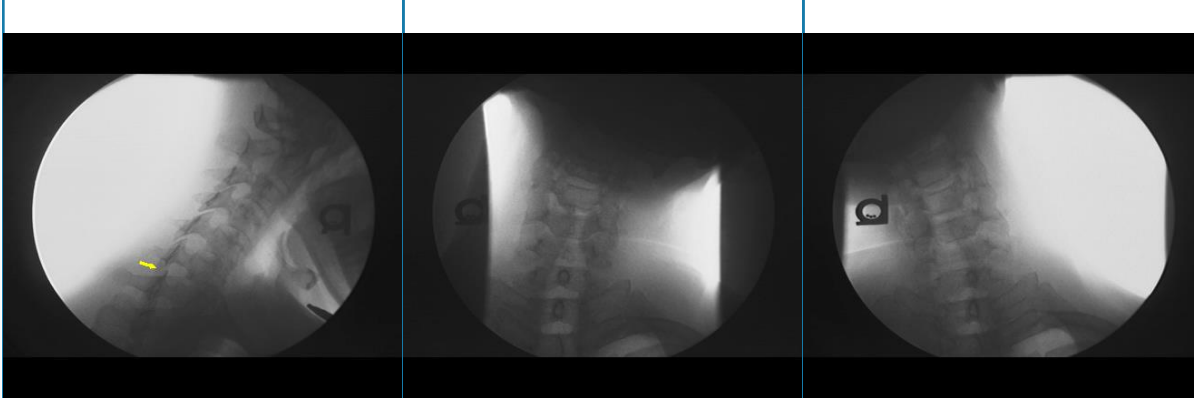

10. oblique flex facet gap notes:

11. lateral flex notes:

12. lateral flex notes:

oblique flex facet gap

lateral flex

lateral flex